症例 11 (60歳代)



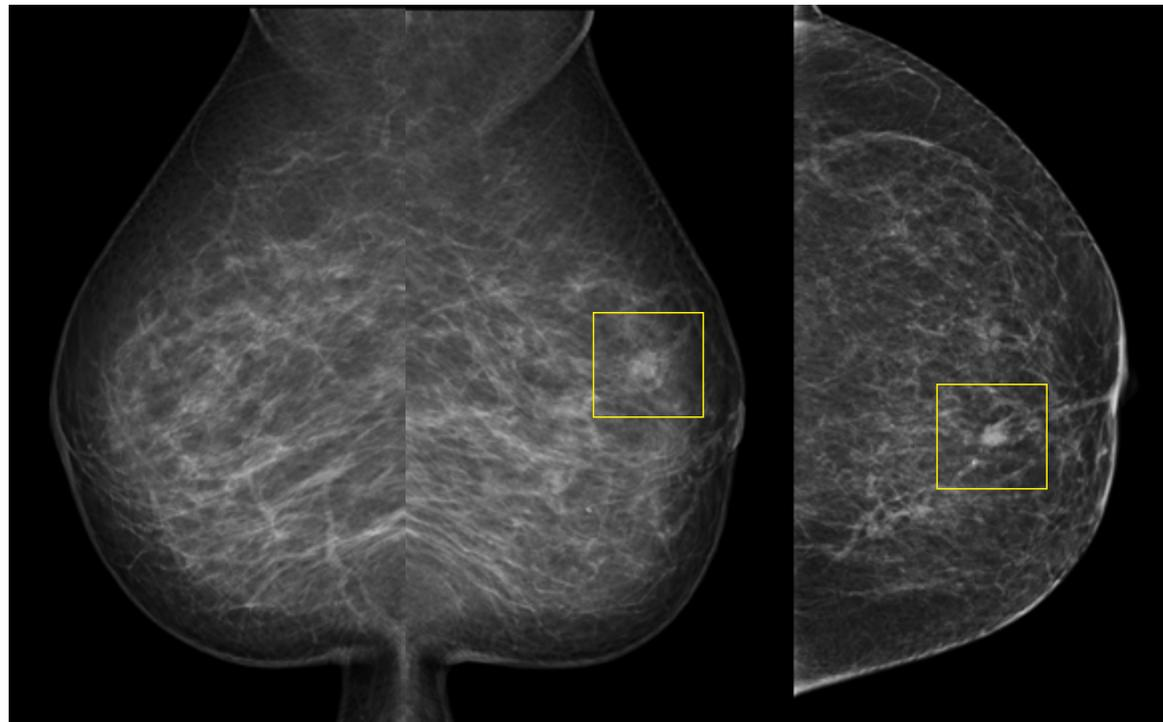

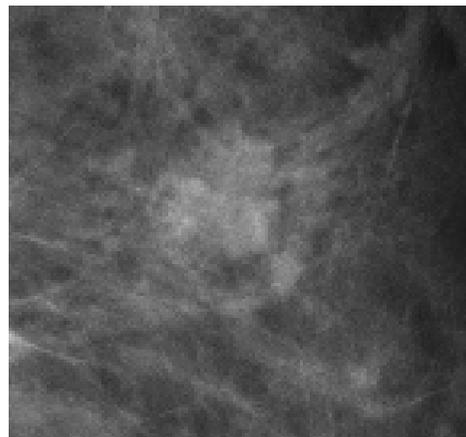

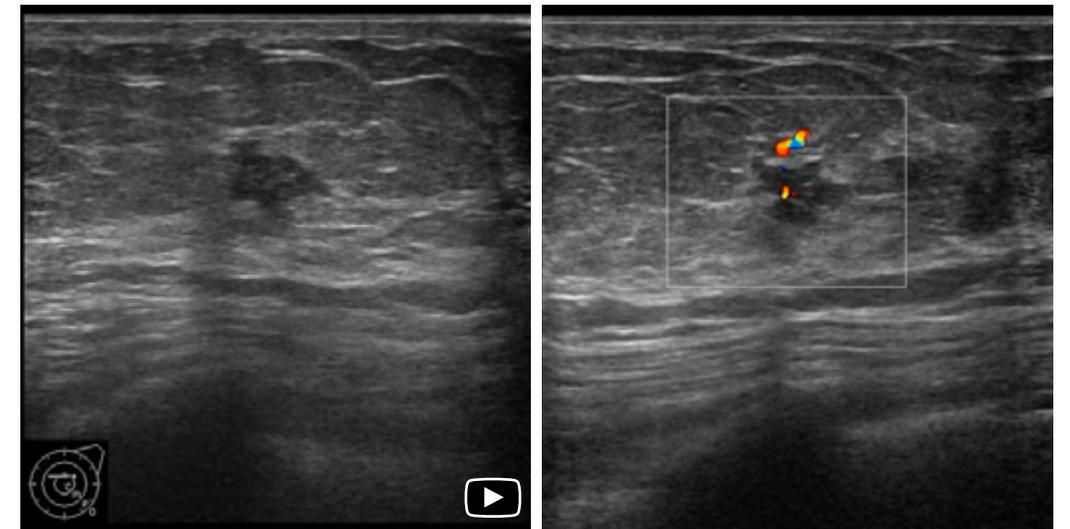

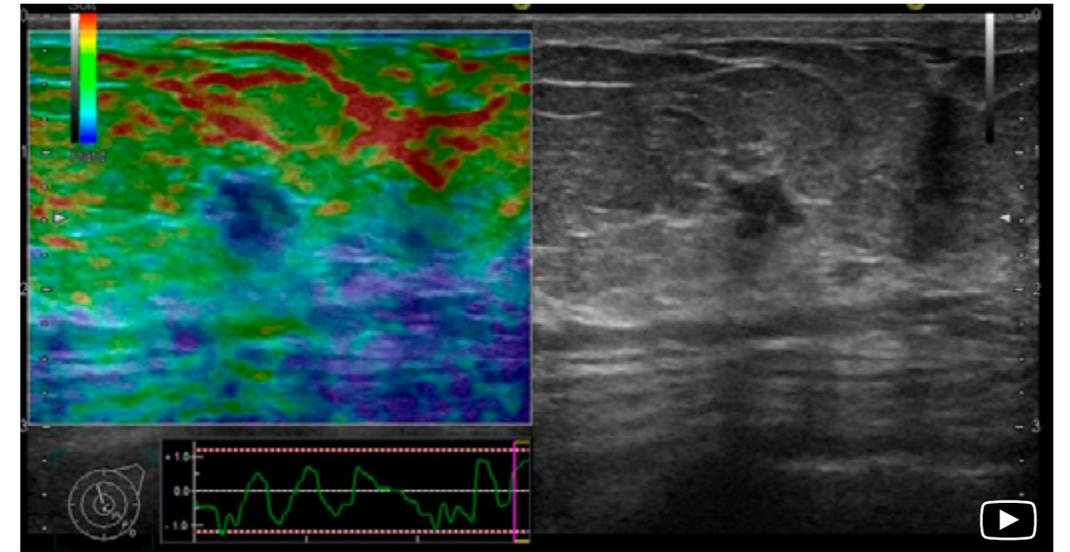

症例 12 (80歳代)



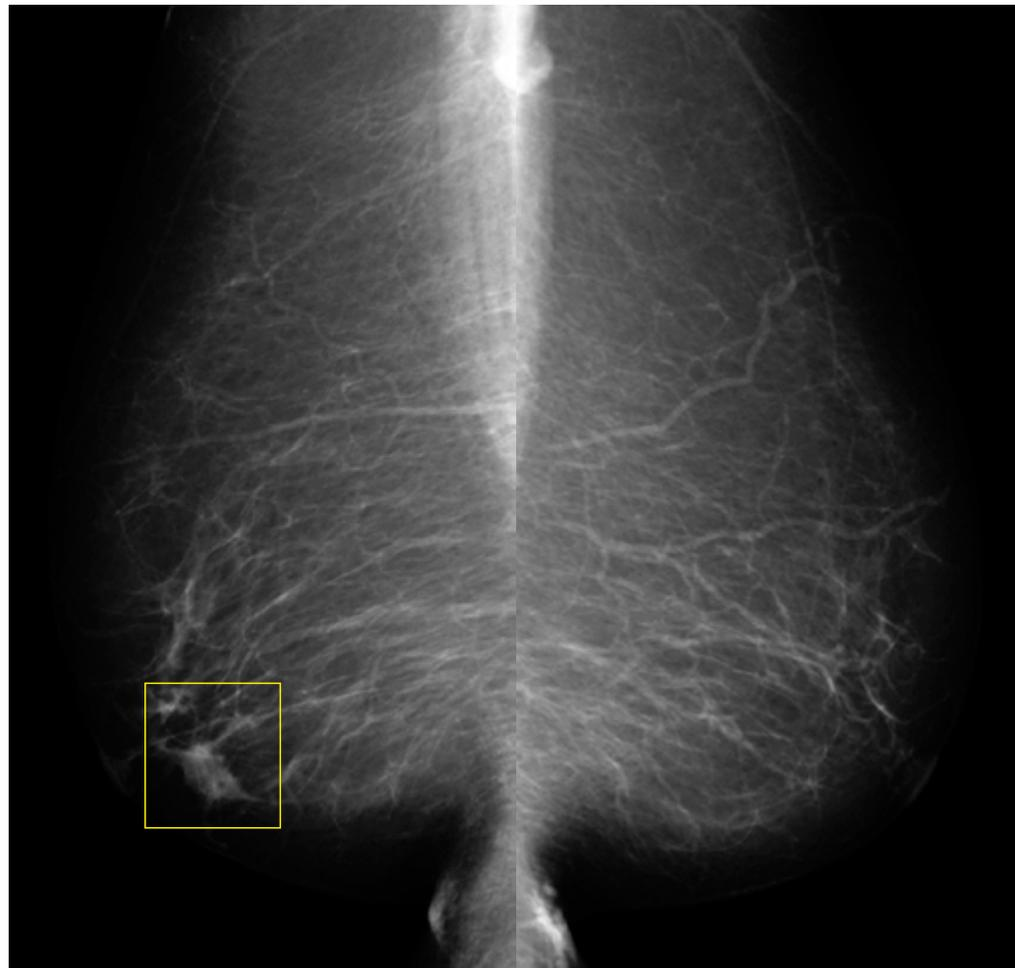

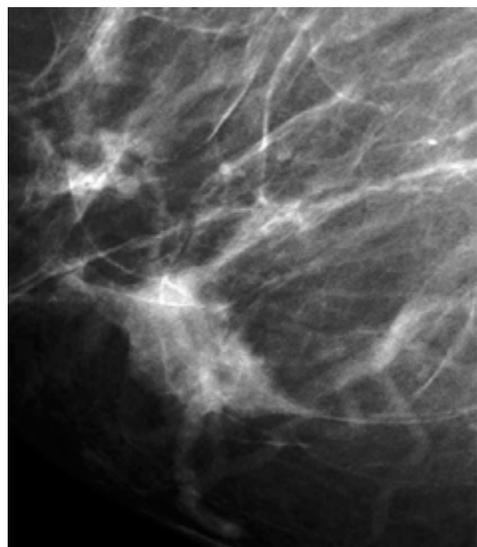

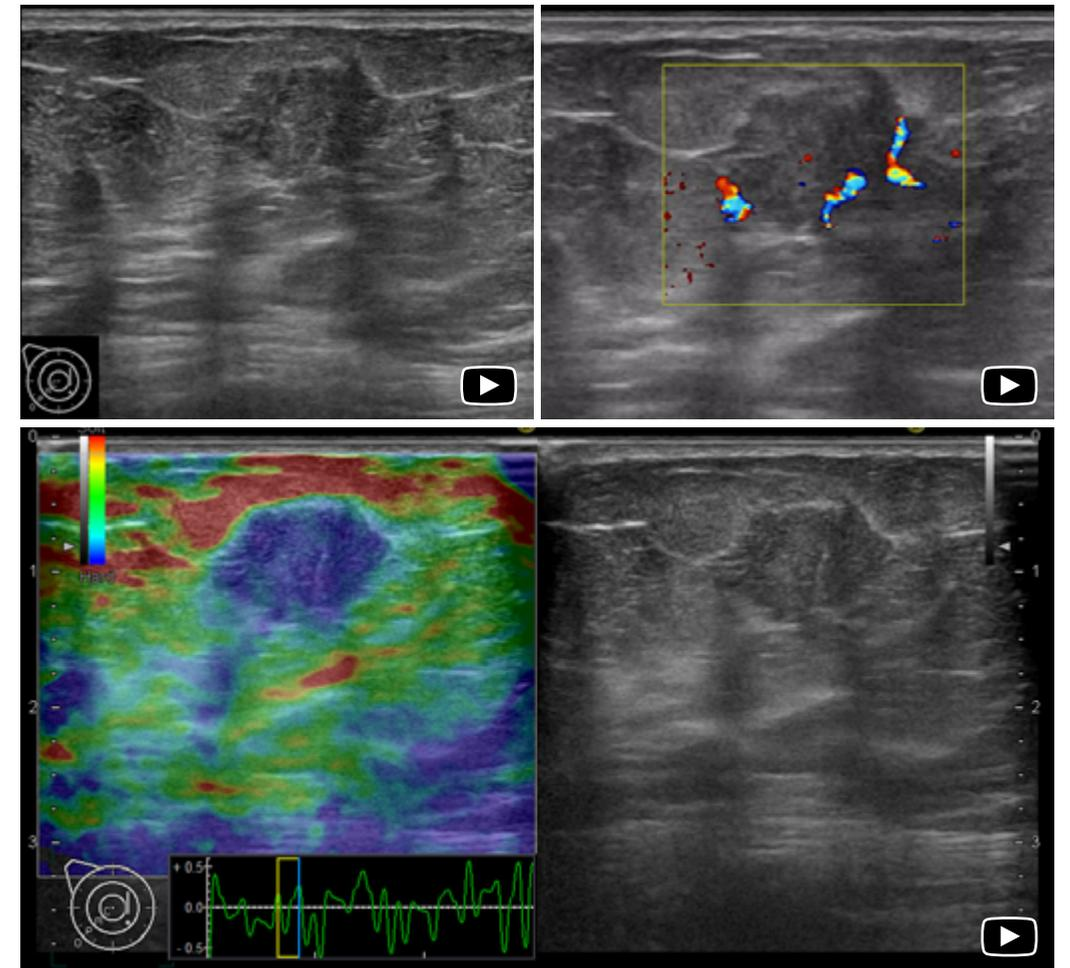

症例 13 (70歳代)



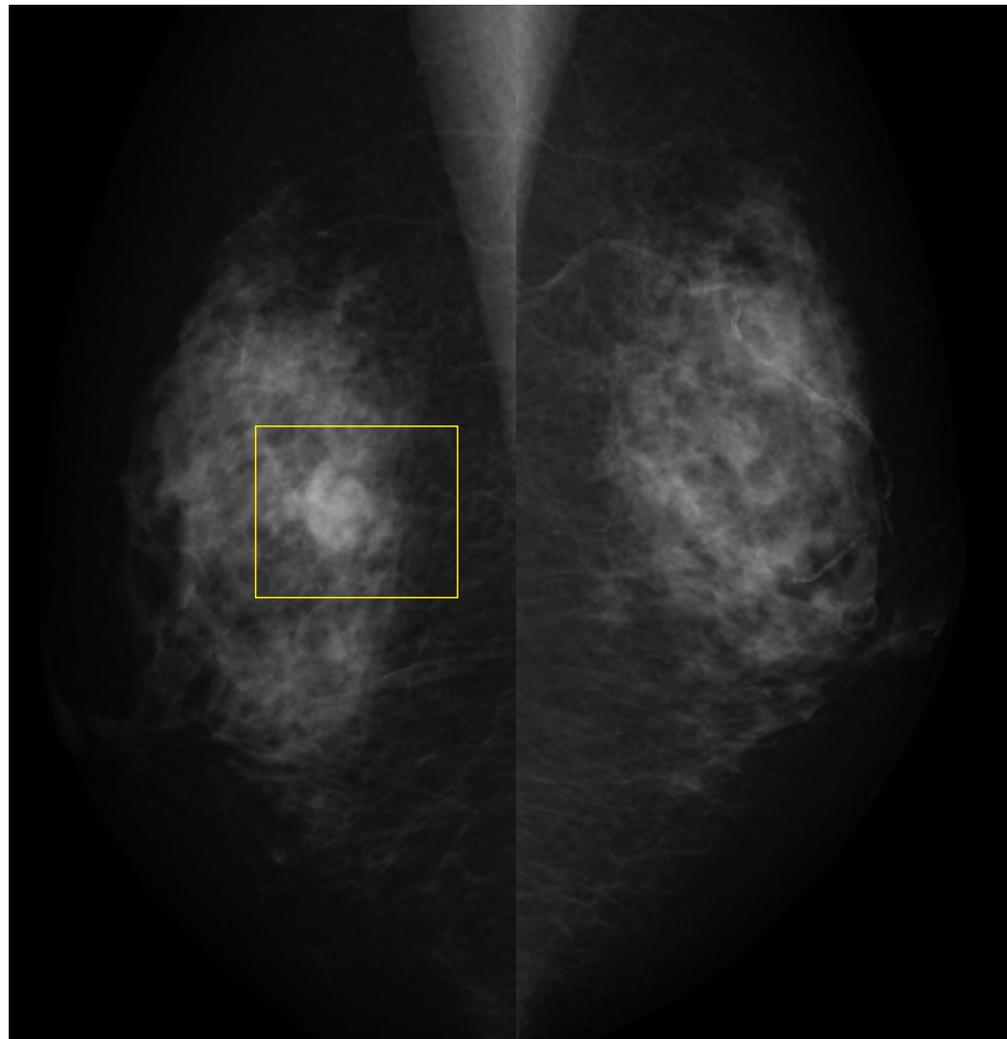

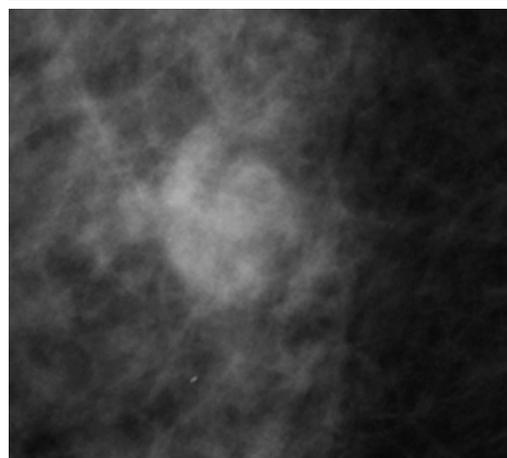

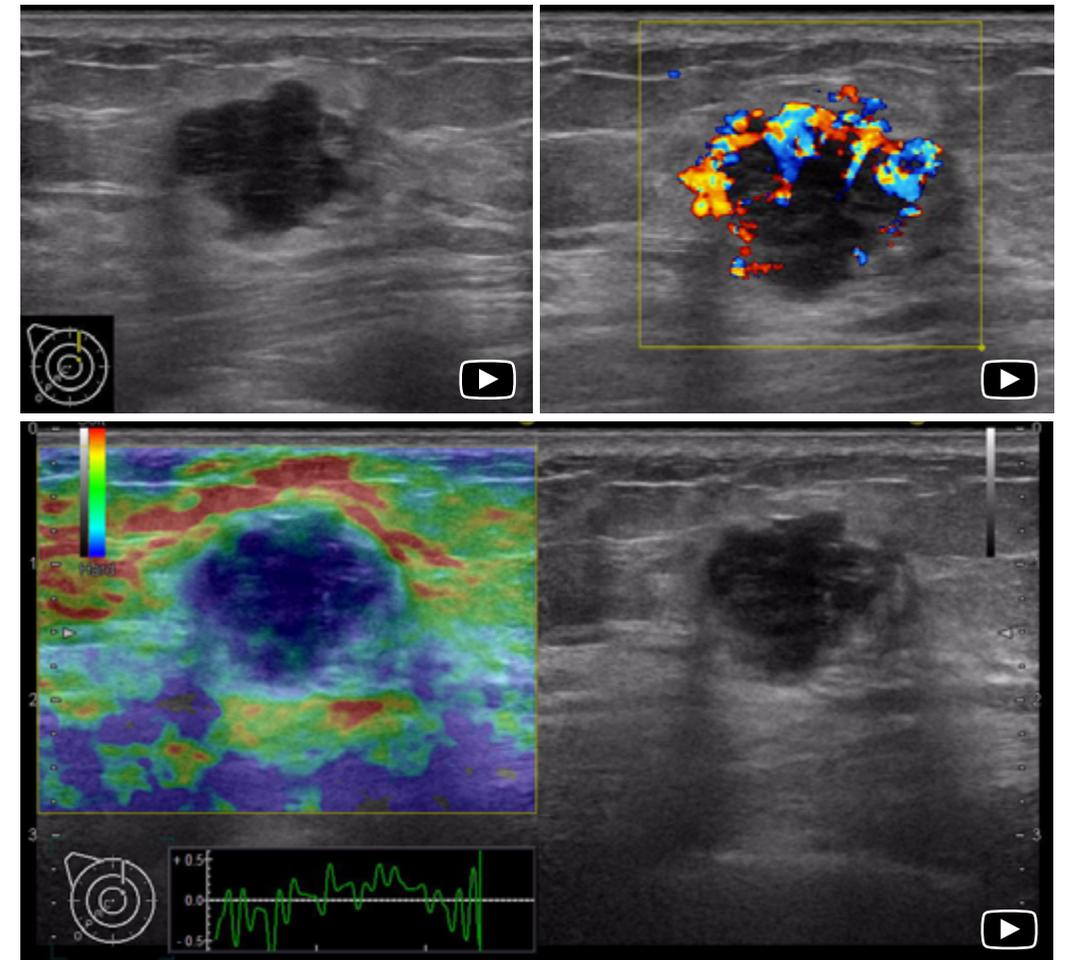

症例 14 (40歳代)



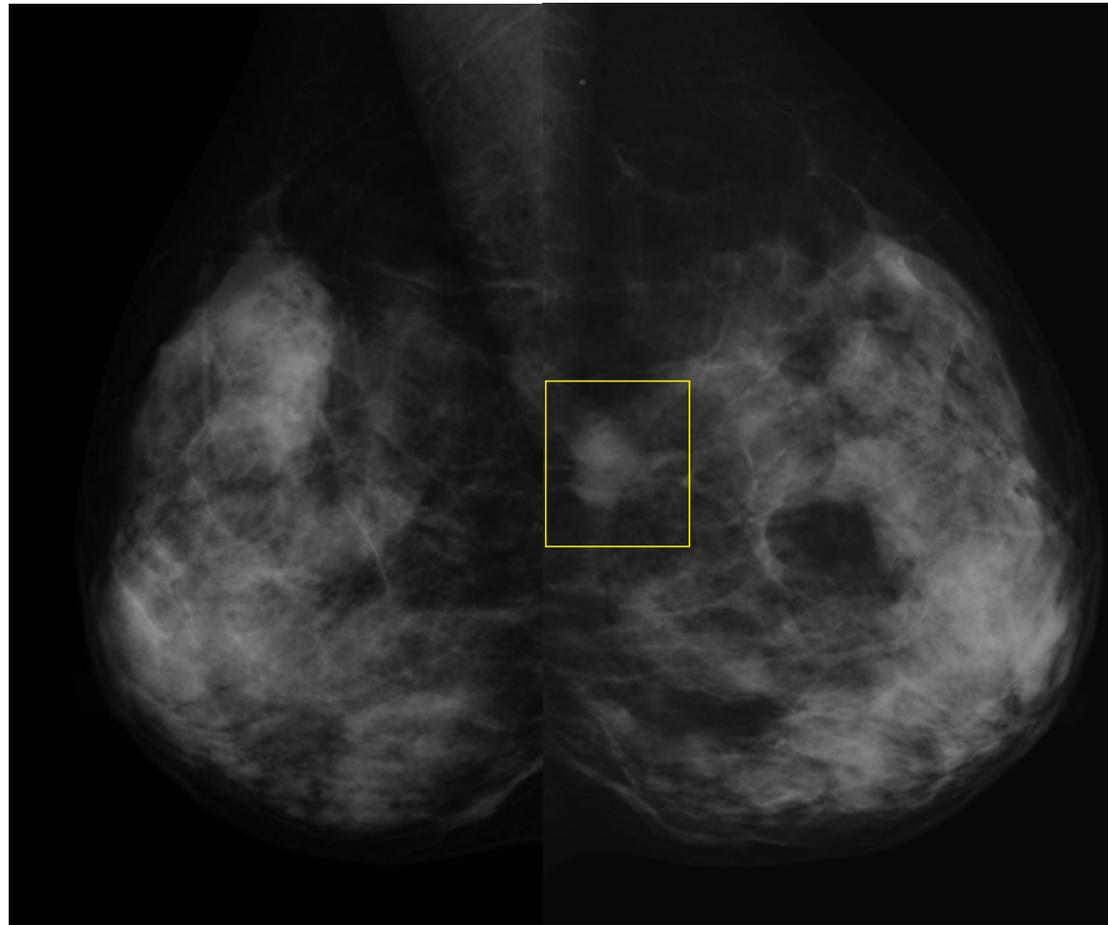

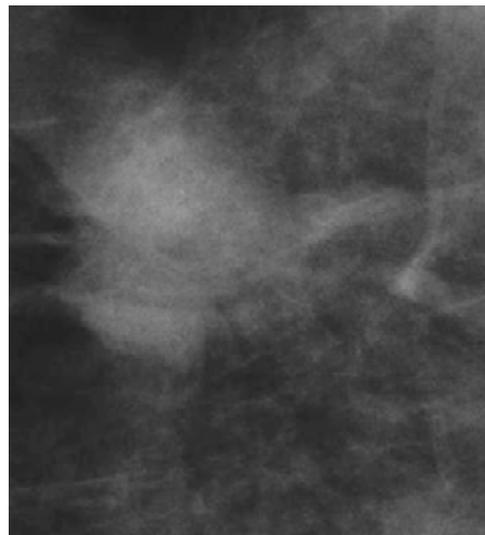

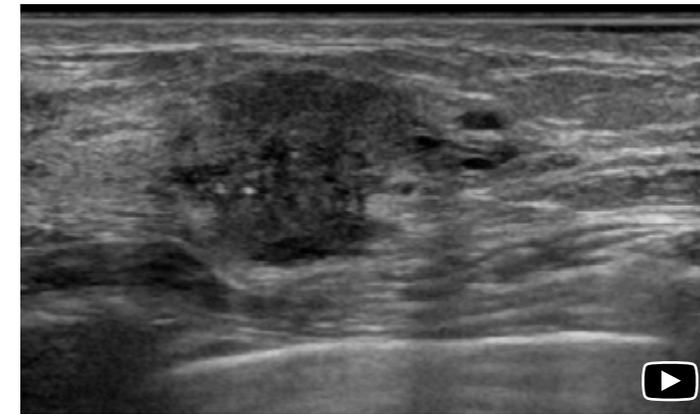

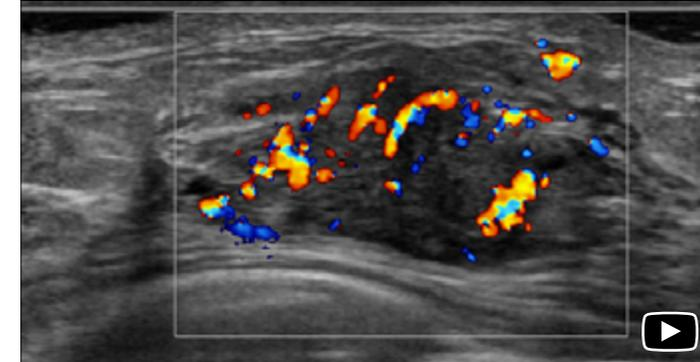

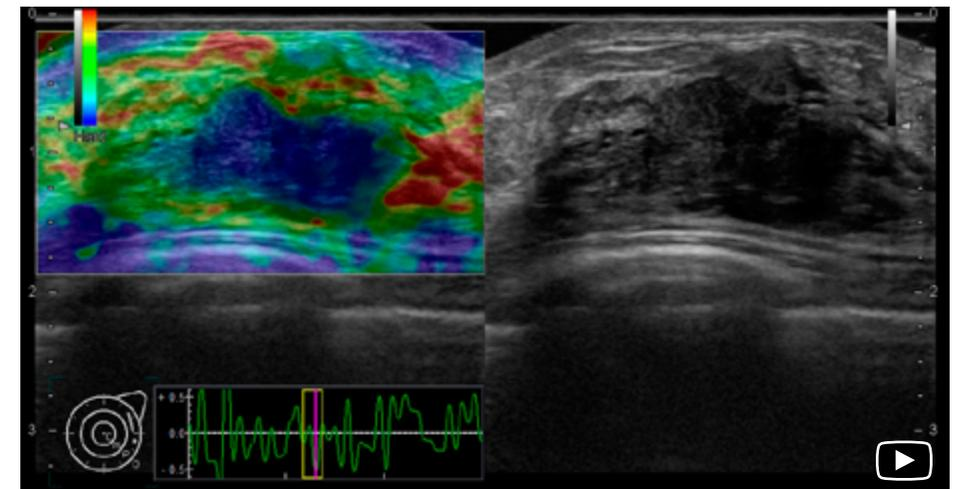

症例 15 (60歳代)



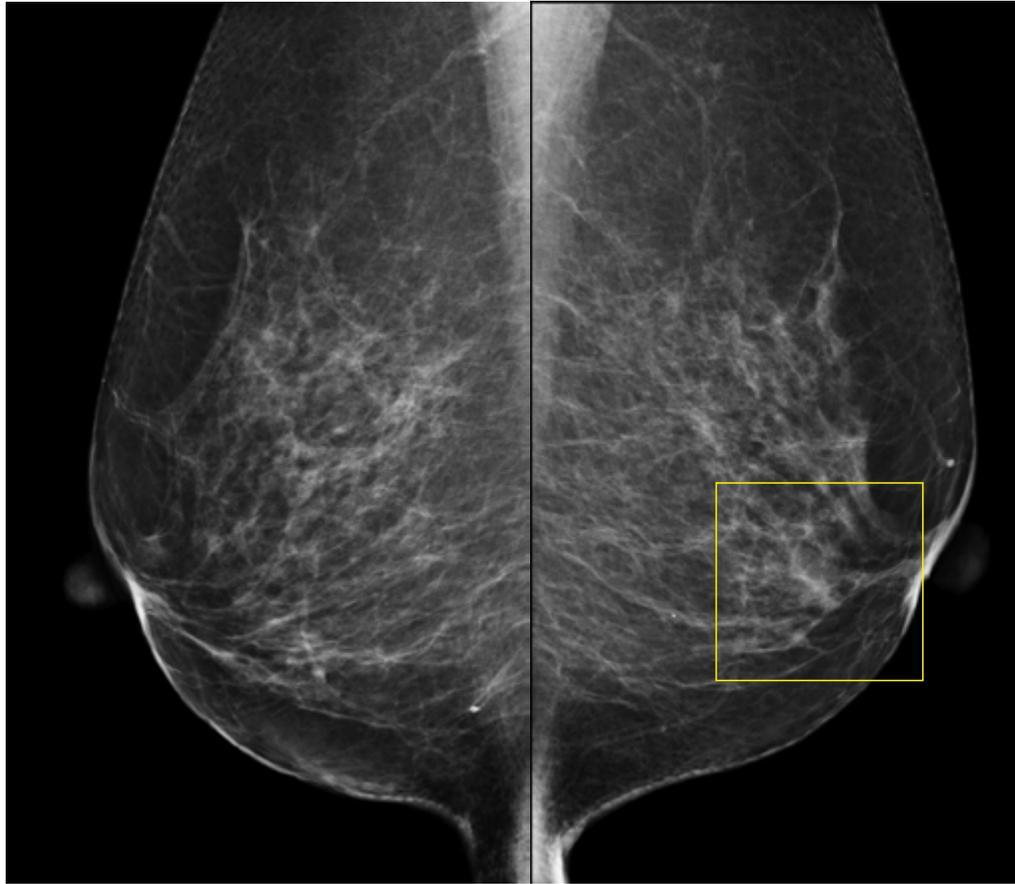

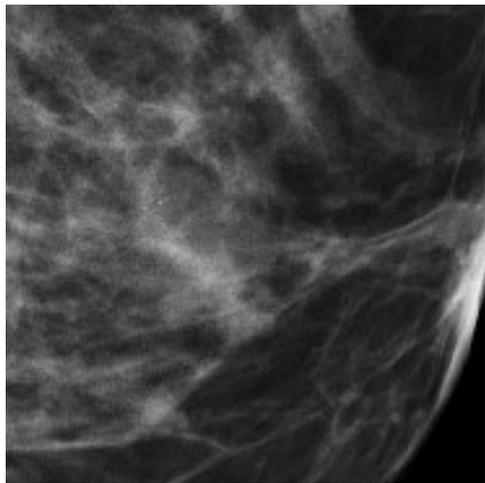

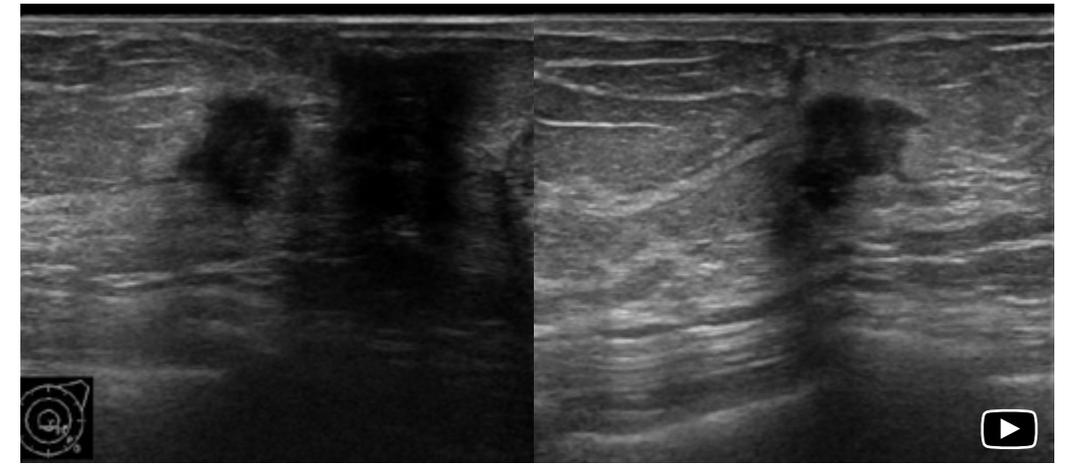

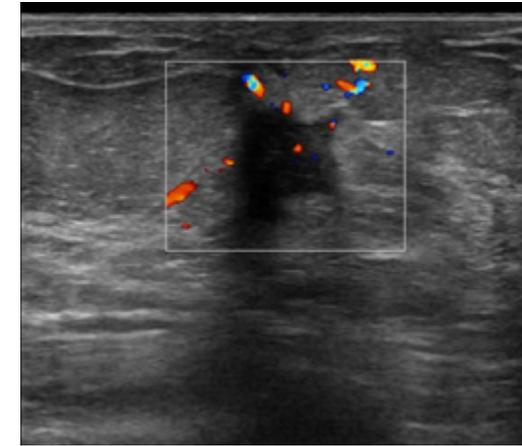

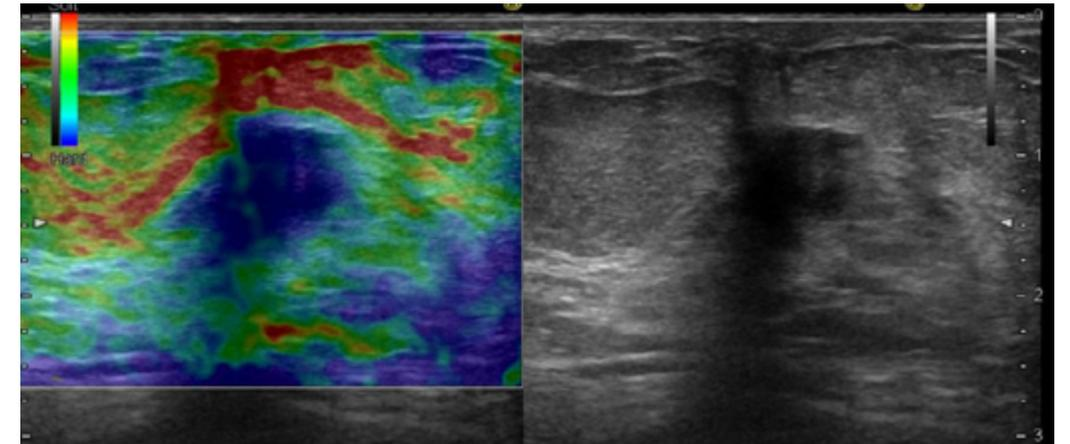

症例 16 (50歳代)



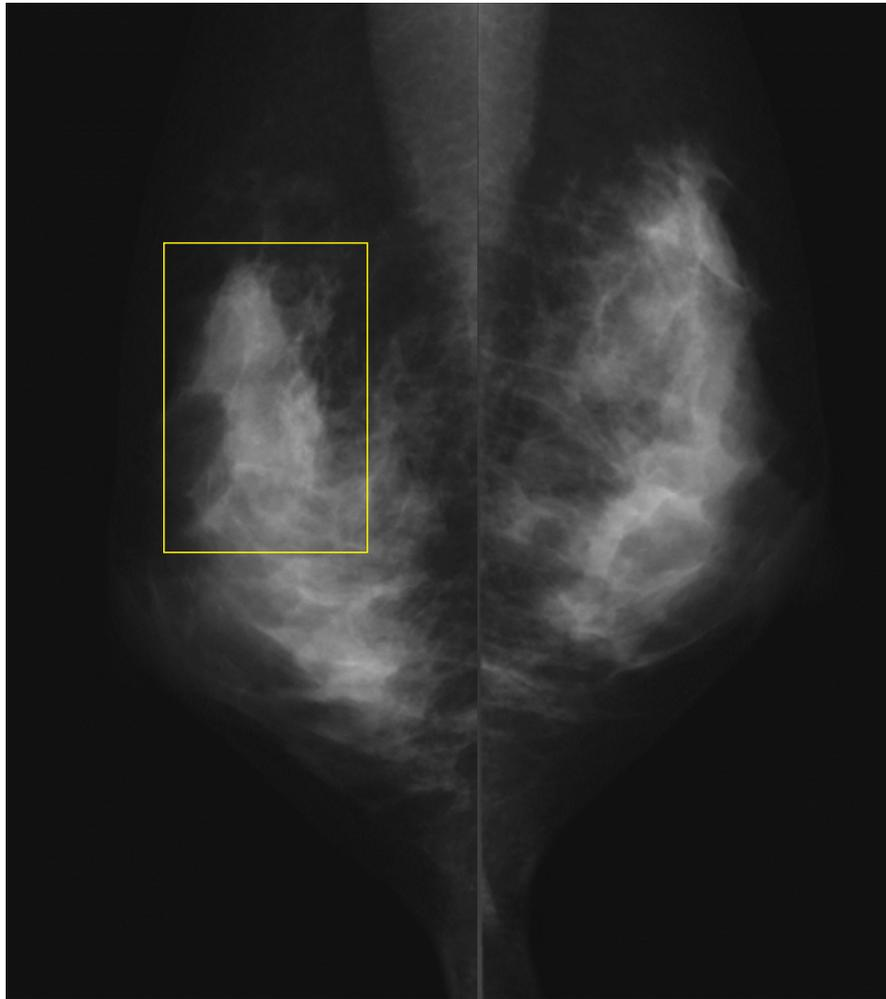

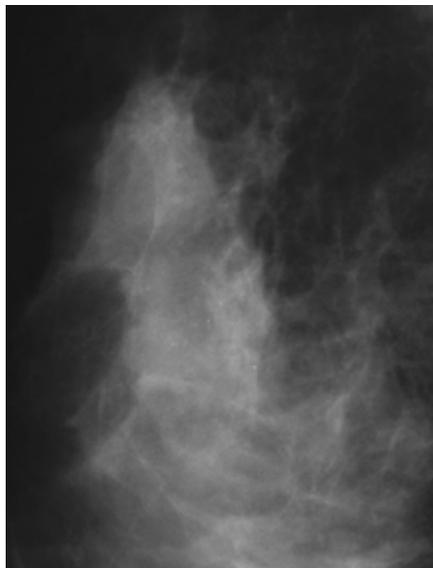

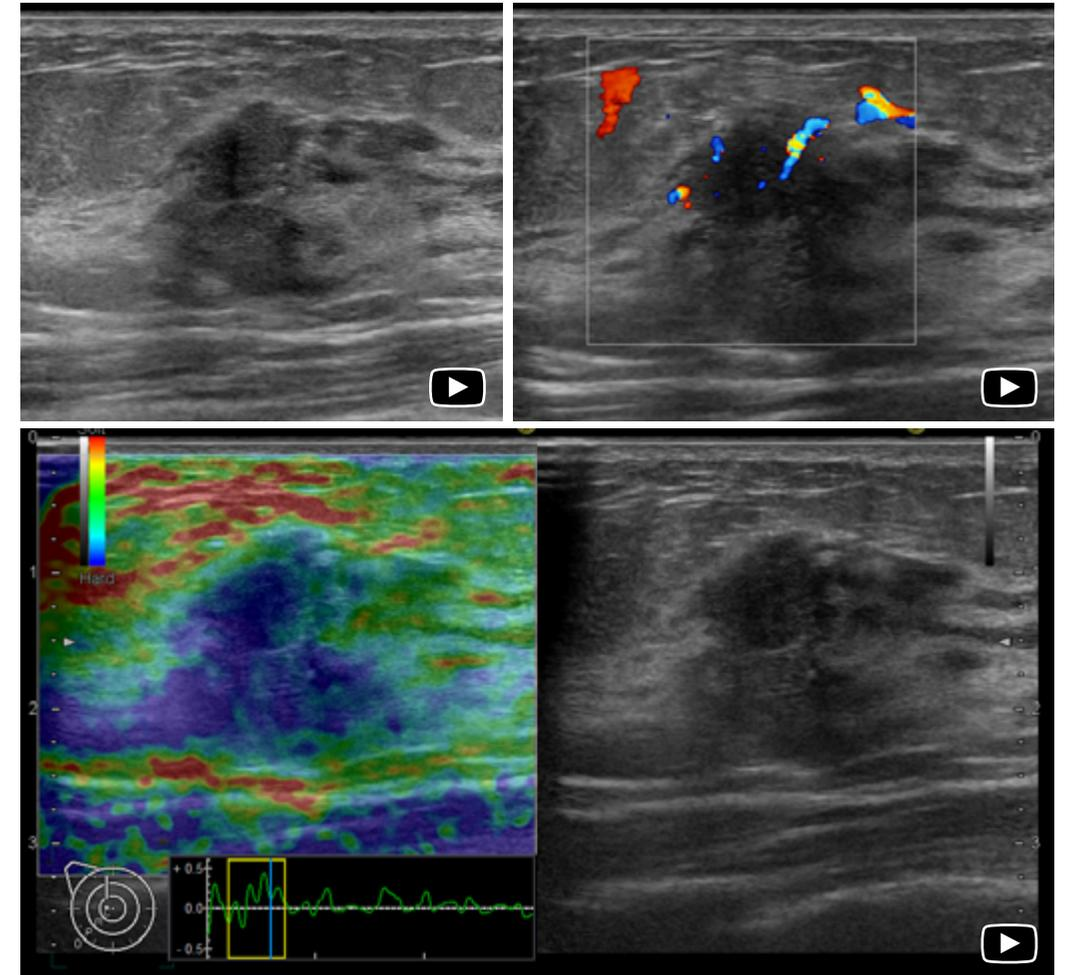

症例 17 (40歳代)



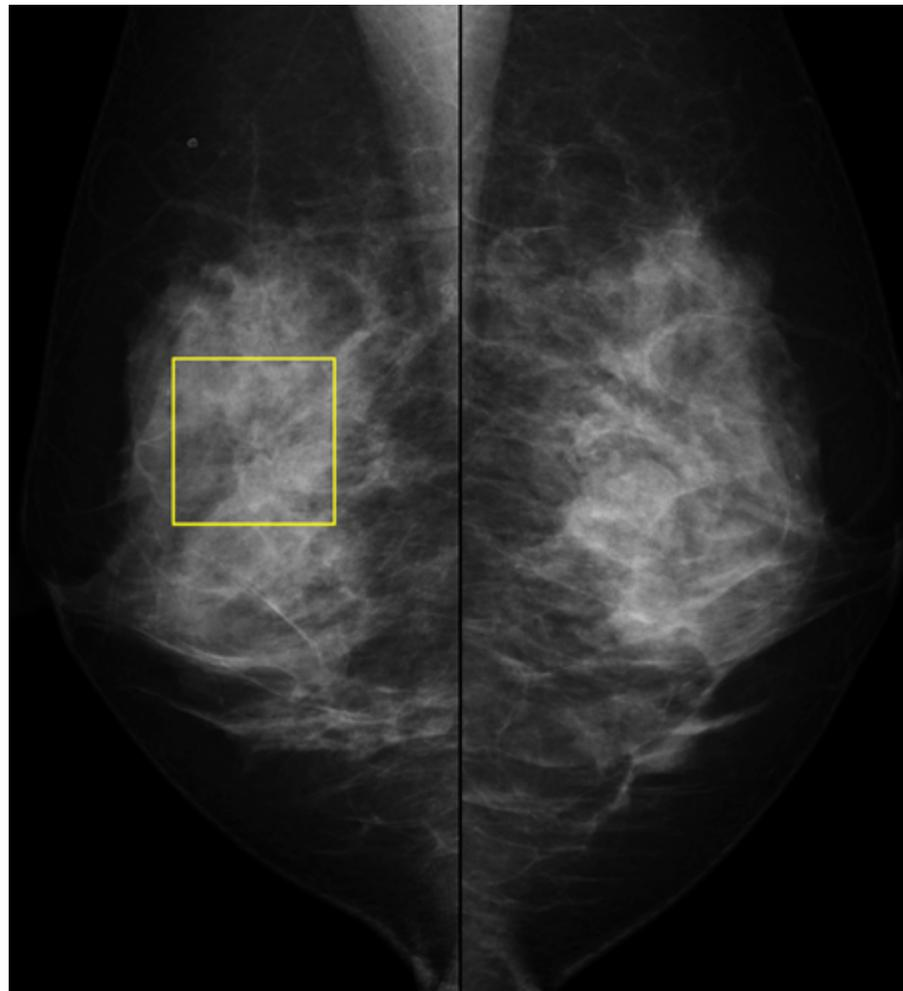

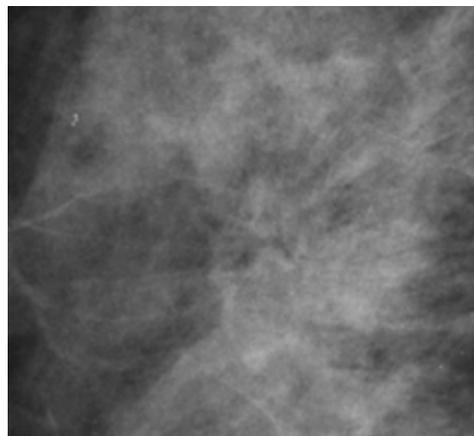

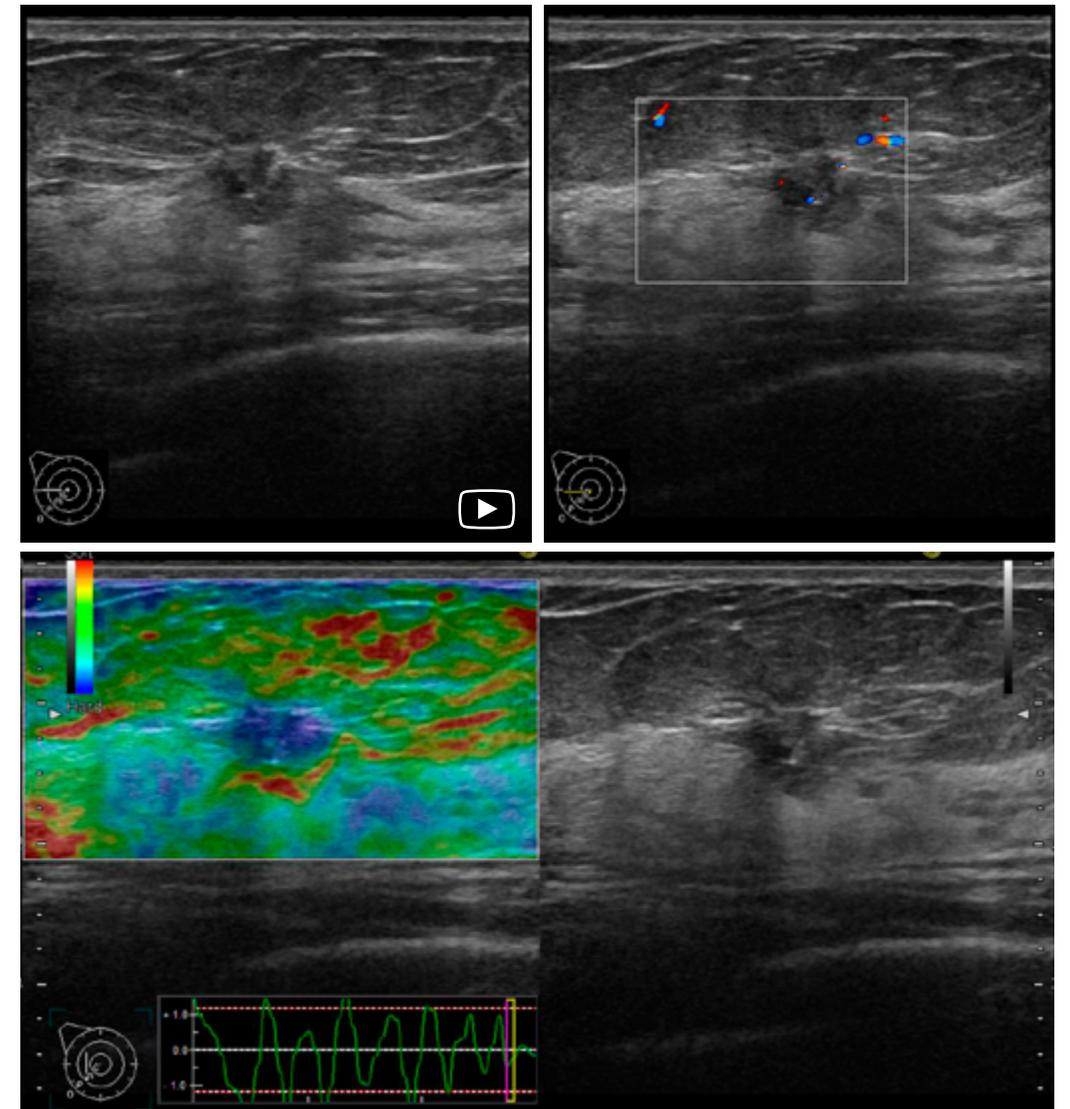

症例 18 (50歳代)



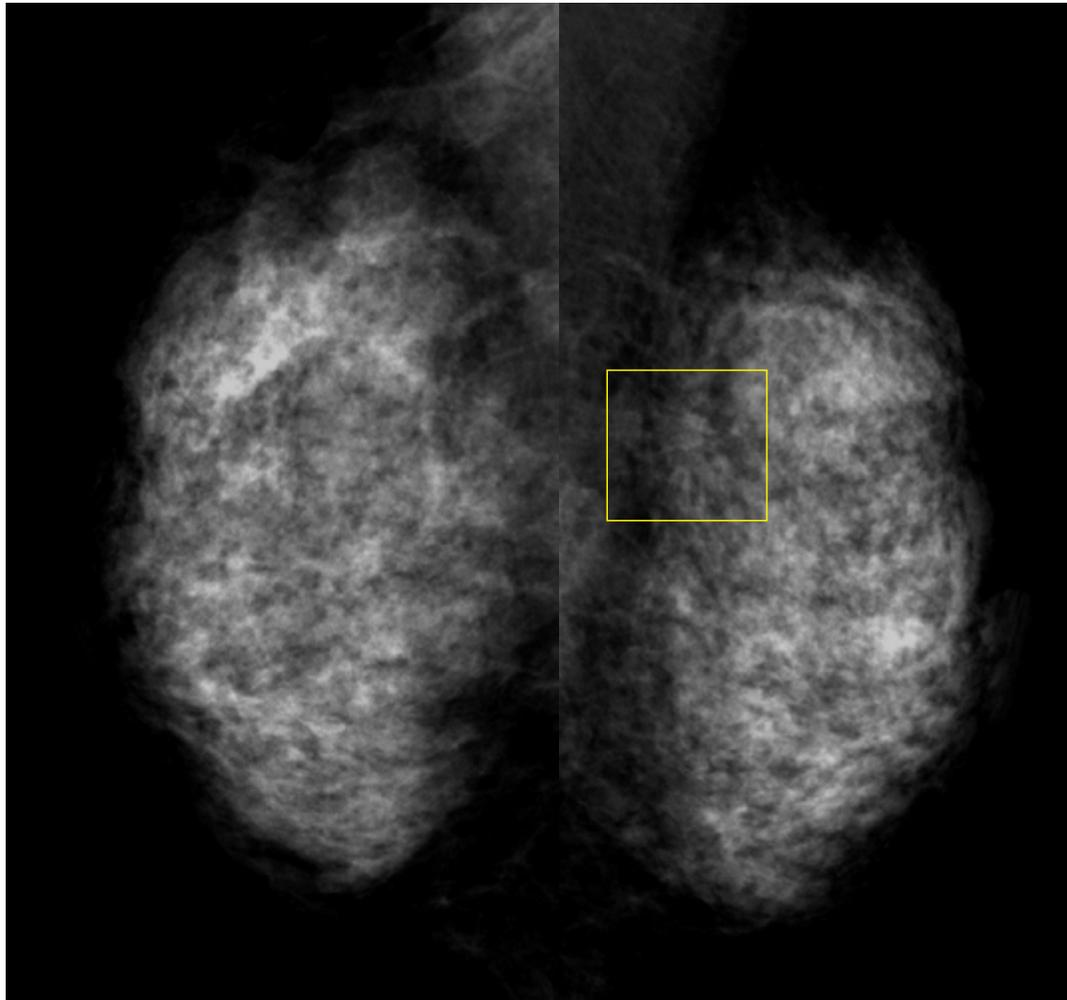

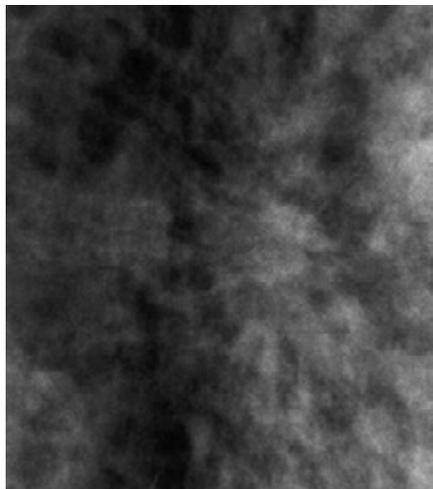

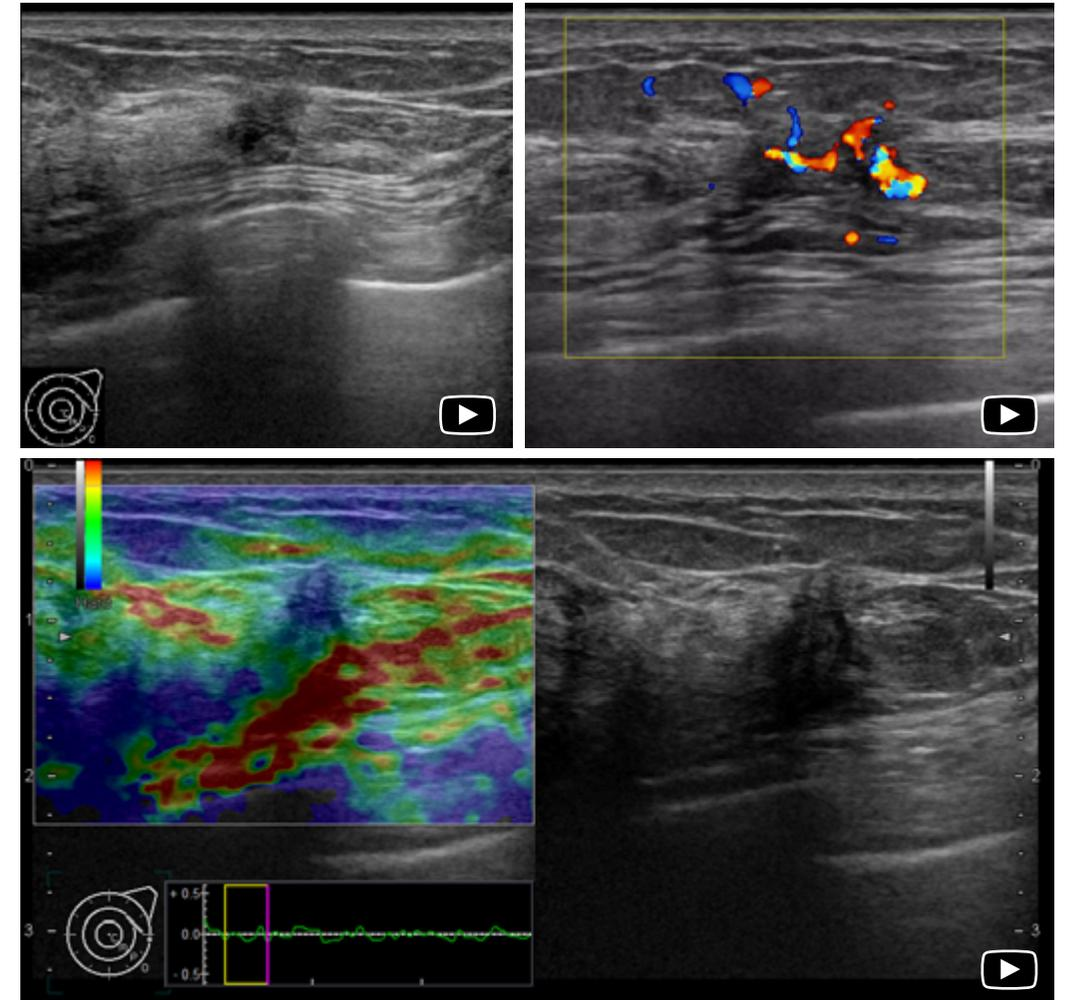

症例 19 (50歳代)



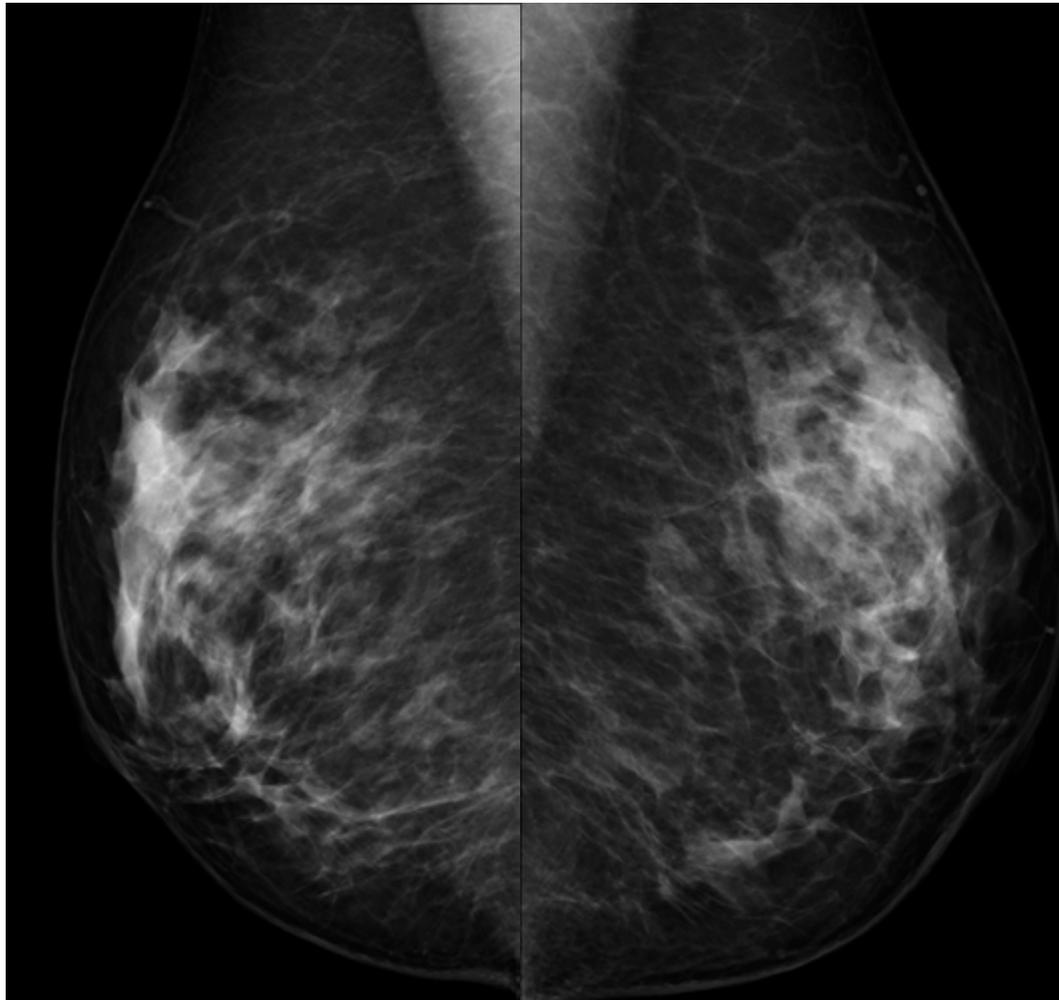

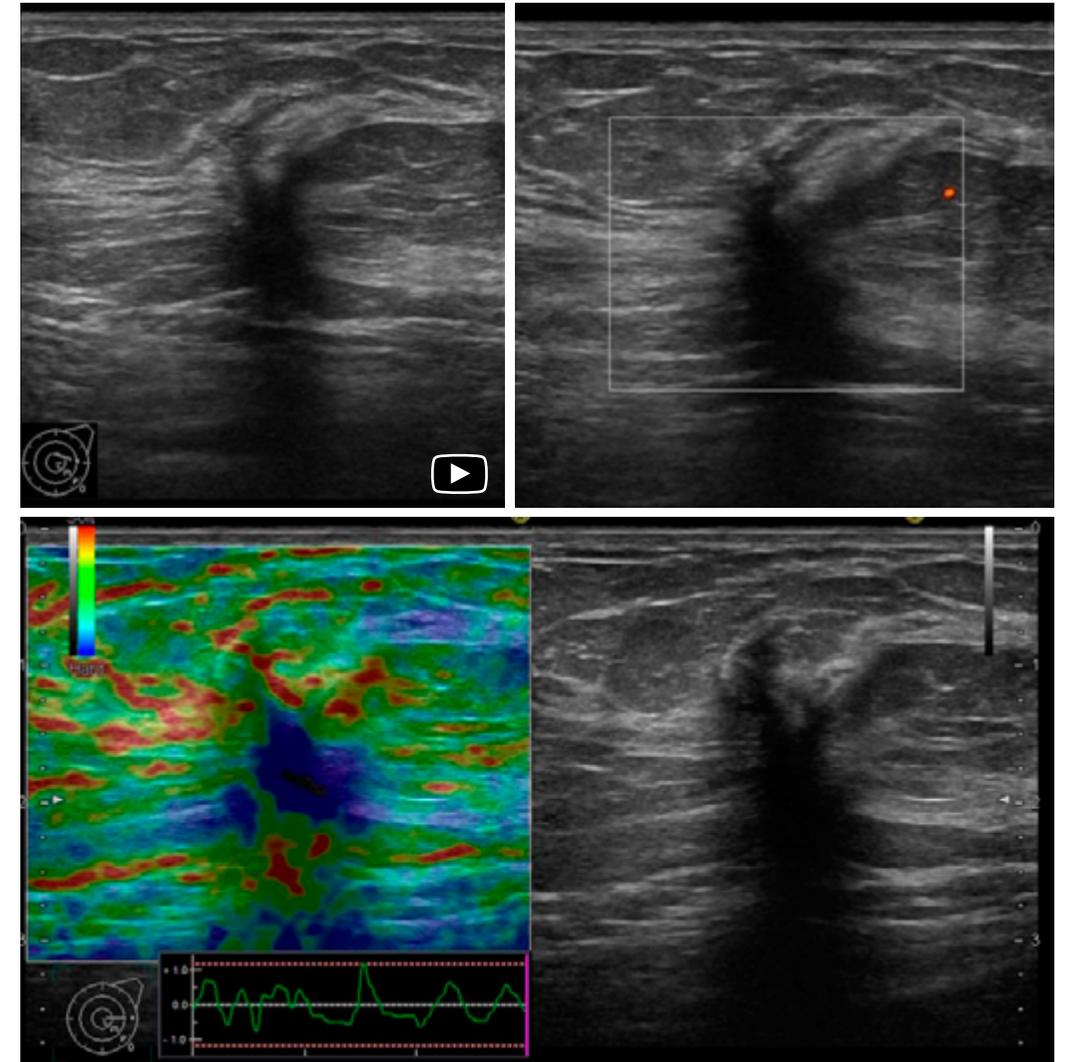

症例 20 (40歳代)

